

www.ijramr.com



International Journal of Recent Advances in Multidisciplinary Research Vol. 10, Issue 06, pp. 8538-8544, June, 2023

# **RESEARCH ARTICLE**

## DISTRACTION OSTEOGENESIS IN MAXILLOFACIAL SURGERY -AN OVERVIEW

### \*Dr. Rohit Narendra Rathod

B.D.S, M.D.S (Maxillofacial Surgery), F.F.A.S, F.H.N.O, P.D.C.R, Fellow-Foundation for Head and Neck Oncology (FHNO) at Shankus Medicity

documented in the literature for distraction Osteogenesis.

### ARTICLE INFO

#### ABSTRACT

Article History: Received 28<sup>th</sup> March, 2023 Received in revised form 20<sup>th</sup> April, 2023 Accepted 16<sup>th</sup> May, 2023 Published online 30<sup>th</sup> June, 2023

#### Key words:

Distraction Osteogenesis, Callotasis, Reconstruction, Callus.

# INTRODUCTION

Definition- Distraction Osteogenesis (DO) is defined as the new bone tissue formation between osteotomized bone segments which are gradually separated by exerting an external force with the help of various distracting devices. The resulting callus tissue in the distraction gap will eventually mineralize, and a new bridge of bone tissue is formed between the osteotomy edges of the original bone segments (1). The history of distraction dates back to 1901, when for the first time Alessandro Codvilla performed the 1st limb lengthening procedure using an external skeletal traction after oblique osteotomy of femur. In 1951, Gavril Ilizarov performed the corticotomy for limb lengthening and postulated the popular Ilizarov's principle of (a) tension and stress effect on genesis and growth of tissues, and (b) influence of vascular supply and loading on shape of bone and joints (2-5). Snyder (1973) did the 1st experimental distraction on dog's mandible6. Joseph McCarthy (1989) was the first to perform extra-oral distraction in human craniofacial region7.In 1995, Polley and Figuera designed the rigid external distractor for mid face. Chin and Toth (1996) did the 1st alveolar distraction (8, 9). Introduction of 1st simultaneous distraction was in 1999 by Molina and Ortiz Monasterio (10).

\*Corresponding author: Dr. Rohit Narendra Rathod,

B.D.S,M.D.S (Maxillo facial Surgery), F.F.A.S, F.H.N.O, P.D.C.R, Fellow-Foundation for Head and Neck Oncology (FHNO) at Shankus Medicity.

**Distraction Phases Latency phase:** Latency phase is the period between performance of osteotomy and start of the distraction, during which soft callus is formed. Time periods usually applied range from 0 to 7 days and coincide with the initial events in the normal process of bone repair. In most cases, the osteotomy creates an initial defect of approximately 1.0 mm. Histologically, the initial clotting is converted at 3 days into granulation tissue (inflammatory cells and fibroblasts), which becomes increasingly fibrous due to the presence of collagen and increasingly vascular through the appearance of new capillaries. At this stage, recruitment of

mesenchymal stem cells from the bone medulla and adjacent

Distraction Osteogenesis (DO) represents a biologic process of new bone formation between the

surfaces of bone segments that are gradually separated by incremental traction, and is also termed as

callotasis, and osteodistraction. It is an advanced surgical procedure of regenerating new bone and

associated soft tissues along with biological tissue adaptation and modification without the need of

any grafting procedures. This article covers a wide range of applications and implications in the field

of oral and maxillofacial trauma, pathology, reconstruction and orthognathic surgeries which are

periosteum begins (13).

**Distraction phase:** The period in which traction is applied to the transport bone fragment and the formation of new immature woven and parallel- fibered bone commences. This phase usually lasts 1-2 weeks, and the traction modifies the normal development of the regeneration process. During this phase, the distraction device is activated by turning some type of axi al screw, usually at 1 mm/day in four equal increments of 0.25 mm each. A dynamic microenvironment is created, with formation of tissue parallel to the distraction vector. The increase in vascular growth is 10-fold that in normal repair, increasing the supply to the fibrous area o fmesen chymal stems cells, which differentiate into chondroblasts (more evident in long bones) and ost eoblasts. The osteoblasts present arise in the number and size of mitochondria, and an increase in cistems of the endoplasmic reticulum with more ribosomes. Daily distraction aligns the collagen fibres in parallel bundles that channel the growing vessels and perivascular cells into longitudinal compartments. Histo-chemical study of this phase by Illizarov (4,5) also showed an increase alkaline phosphate, pyruvic acid, and lactic acid (products of enzymatic metabolism). It appears that the moderate and controlled tension exerted by the distractor on the granulation tissue produces a greater differentiation of mesenchymal stem cells into osteoblasts and also favours a higher production of bone proteins by osteoblasts (13). Mofid et al. (16) experimentally modified the protocol established by Ilizarov, based on the improved regeneration produced by compression in fracture callus. In a rabbit mandibular elongation model, they applied tension and compression (1 mm/day) on alternate days for 3 weeks. After the distraction phase, the dynamic histomorphometic study showed a higher mineral apposition index in the distraction- compression group versus a distraction-only group (3.2 µm/day vs 2.1 µm/day). At 5 weeks of consolidation, the thickness of cortical areas was also significantly greater in the distraction-compression group than in the distraction group (83% vs. 49%).

Consolidation phase: Consolidation phase is the period that allows the maturation and corticalization of the regenerated bone. Typically, the consolidation phase is twice as long as the time required for activation. In cranio facial bones, a 3-5 week phase is recommended for children and a 6-12 week phase for adults, although the appearance of bone with identical characteristics to those of the initial bone may take more than a year. Once the distraction is ended, the central fibrous and osteoid areas ossi fy and gradually mineralize in a largely intramembranous manner in facial bones, becoming immature bone that will form remodelling areas for transformation into mature lamella bone. In maxillary bones, the ossification is largely intramembranous, although foci of endochondral ossification have been reported by some authors. Such foci may result from the instability of the bone fragments or from a high distraction rate and don't interfere with the final regeneration, although this phenomenon has yet to be elucidated (17).

### CLASSIFICATION OF DISTRACTION OSTEOGENESIS

### Types of DO

According to Distraction technique

### Can be further divided

**Classification based on Distraction devicesL:** The external devices are attached to the bone by percutaneous pins connected externally to fixation clamps. The fixation clamps, in turn, are joined together by a distraction rod which when activated, effectively pushes the clamps and the attached bone segments apart, generating new bone in its path. Depending on the direction of lengthening, devices have been classified as unidirectional, bidirectional, or multidirectional devices. <sup>(1)</sup> Internal devices are placed subcutaneously or within the oral cavity i.e. intraorally. They can be placed above i.e. extra mucosal or below i.e. sub mucosal or buried under the soft tissue. Devices attached to the bone are bone-borne; to the teeth are tooth-borne or attached to the teeth and bon es are the hybrid type of distraction appliances.

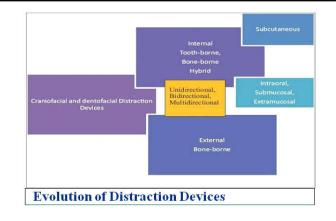

**Mandibular Distraction:** Snyder and co-workers (1973) using an external distractor, primarily investigated the gradual distraction of mandible in canines. This was the first report demonstrating the application of Illizarov's principles in the cranio facial sk eleton. <sup>(2)</sup> In 1989, McCarthy and colleagues were the first to clinically apply extraoral distraction osteogenesis on 4 boys with congenital anomalies such as hemifacial microsomia and Nager's syndrome. <sup>(3),(4)</sup> Guerrero in 1990, whilst using an intraoral tooth-borne hyrax-type device in patients with transverse deficiencies developed a midsymphyseal mandibular widening technique. <sup>(5)</sup>

Though the application of osteodistraction to the human cranio facial skeleton demonstrated successful results, the first extraoral devices were capable of only unidirectional mandibular lengthening, either horizontal or vertical. Unidirectional mandibular lengthening provided complete correction of linear discrepancies only. However several deformities offen involve the ramus, the corpus, and the angle of the mandible. Restoration of the mandible in such cases requires multidirectional devices. Molina and Ortiz-Monasterio were the first to use bidirectional osteodistraction in the mandible  $^{(6)}$  by creating two distraction sites via doublelevel corticotomies, this enabled them to lengthen both the parts of the mandible simultaneously. In order to correct mandibular deformities in three- dimensions, independent lengthening of mandibular corpus and ramus must be combined with gradual angular adjustments. As a result, several multidirectional distraction devices were developed, thereby allowing manipulation of bone segments in multiple planes of space. The ACE/Normed multidirectional Distractor was developed in cooperation with Bitter and Klein, the Multiguide Mandibular Distraction Device and the Multi Vector Mandibular Distractor were developed by McCarthy's group. <sup>(7)</sup> Despite the advantages of extraoral distraction devices the patients were apprehensive of wearing bulky external devices due to social in convenience and the potential of permanent facial scars. These disadvantages and limitations were the primary driving force for the evolution of m andibular lengthening and widening for the development of intraoral devices.

The initial development of intraoral mandibular distraction devices progressed in two directions (1) miniaturization of external devices, (2) modification of available orthodontic devices. In 1994 McCarthy and coworkers developed a miniaturized bone-borne Uniguide Mandibular Distraction device suitable for intraoral placement, similar to his extraoral device. At the same time, Wangerin in Germany designed a similar device, the intraoral Titanium Mandibular Distractor which eliminated the tendency towards rotational movement. <sup>(8)</sup> The major advantages of the intraoral devices were the inconspicuous nature of the devices and absence of facial scars. However intraoral devices have design limitations primarily related to the limited size of the device and restricted access to the oral cavity. Due to these limitations, further development of intraoral devices took an alternative approach. They were (1) the design of specialized devices based on anatomic location or clinical application. (2) The development of a universal device adaptable to any situation in the craniofacial region. (3) The fabricaton of a custom made, individually preprogrammed device.

Vasquez and Diner developed two types of intraoral boneborne device for mandibular lengthening based on anatomic location of distraction, horizontal corpus or ascending ramus.  $^{(9),(10)}$  The Dynaform Intraoral Distractor developed by Guerrero and Bell is an example of distraction device that can be universally adapted based on the clinical application or anatomic location of the deformity. (11) Razdolsky developed a series of tooth-borne and hybrid ROD devices (12),(13) In addition he designed a special laboratory instrument to allow preprogrammed fabrication of the device along the predetermined axis of distraction based on preoperative records. Similar to the development of the extraoral devices, recently developed intraoral devices have evolved from unidirectional to bidirectional to multidirectional distraction. Walker developed a bidirectional buried mandibular distractor that allows mediolateral adjustments during bilateral sagittal mandibular distraction  $^{\rm (14)(15)}$  and Triaca and co-workers developed the Multi-Axis Intraoral Distractor, the only truly three-dimensional intraoral distractors available today. (16) Many other recent developmental advances include curvilinear, motorized, and hydraulic distraction devices. The curvilinear distractors allow sagittal distraction along the curvilinear path that closely mimics the natural growth pattern of the mandible. Motorized and hydraulic distractors with remote activation and monitoring allow precise directional control, as well as calibration of distraction forces. This simplifies the distraction activation procedure for patients and parents.

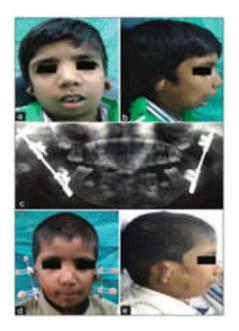

Figure 1. (a,b) Pre-opeative frontal and lateral view of patienti with Tracher Colline syndrome, (c) Panaromic radiograph with distractor (d,e) post-operative view showing imprivement in profile

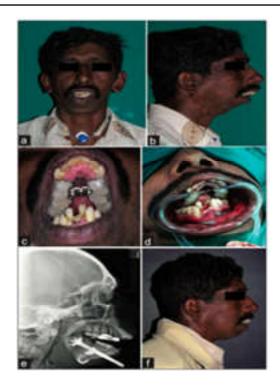

Figure 1. (a,b) Pre-opeative frontal and lateral view of patient 2 with taceostomy *in situ*, (c) palatal distraction with hyrax expander (d) Patient with intraoral distractor, (e,f) post distraction lateral cephalog ram and lateral view

**Maxillary and Midface Distraction:** In 1993 R achmiel and co-authors first demonstrated the possibility of maxillary distraction in their study; they performed midface gradual advancement on five sheep. <sup>(17)</sup> In 1995, Block and associates demonstrated anterior maxillary advancement using toothborne distraction devices in dogs. <sup>(18)</sup> In 1996, Rachmiel and colleagues reported on multiple segmental distraction of the facial skeleton in three young adult sheep. <sup>(19)</sup>The results of the study indicated that multiple segmental distractions may provide improved three-dimensional control correction of complex facial deformities. Maxillary distraction has also been experimentally evaluated by Carls and colleagues as a potential treatment for velopharyngeal incompetence. <sup>(20)</sup>They believed that distracting the hard p alate tow ard the posterior ph aryngeal wall would eliminate velopharyngeal incompetence, provided that the short soft p alate had satisfactory muscle function.

One of the first clinical applications of mid face distraction in humans was reported in 1995 by Polley and co-authors, which used an externally fixed cranial halo to distract the midface. The advantages of rigid external distraction (RED) are that it is a fairly simple technique to apply intra-operatively, it is easy to activate for patients and can be removed without the need for a second operative procedure at the completion of consolidation. <sup>(21)</sup>Polley and Figueroa's group demonstrated that full correction of the mid face deficiency, including both the skeletal and soft tissue deficiency, was possible with their technique.  $^{(22)(23)}$  Cohen developed the Modular Internal Distraction (MID) System in1995.  $^{(24),(25)}$  In 1996, Chin and Toth reported on patients who underwent Le Fort III midface advancements with gradual distraction using internal devices with a protocol different from the traditional Ilizarov protocol. <sup>(26),(27)</sup> No latency period was observed; distraction was initiated intra-operatively and completed in the early postoperative period. With this protocol long-term stability was found to be good and the devices did not necessarily require

removal. Ortiz-Monasterio and Molina in 1999 introduced a technique for simultaneous mandibular and maxillary distraction using only mandibular devices to simplify distraction in patients needing simultaneous maxilla-mandibular correction.<sup>(28)</sup>

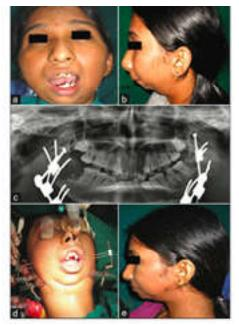

Figure 3. (a,b) Pre-operative frontal and lateral view of patient3 with Treacher colline syndrome, (c) panaromic radiograph with distractor, (d) patient with distractor, (e) post-operative view showing im provement in profile

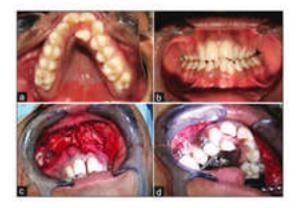

Figure 4. (a,b) Pre-operative view showing narrow palata arch and malocclusion, (c) intra operative image showing lefort 1 osteotomy, (d) palatal distraction with hyrax expander

**Bone transport:** Bone transport is a distraction osteogenesis technique for treating long bone defects that result from trauma, oncologic resection, or congenital anomalies. The concept includes resection of a pathologic bone followed by gradual transport of an osteotomized healthy bone segment (transport disk) via a distraction device across the area of defect. As the transport bone segment is advanced new bone tissue is generated, gradually filling the defect. After the transport disk reaches the opposite host bone segment, the intervening fibrous tissue is removed followed by application of compression between the transport and host bone segments at the docking site. In 1990, Constantino and co-workers demonstrated the feasibility of bone transport techniques for segmental mandibular regeneration using a canine model. <sup>(29)(30)</sup> Segmental mandibular defects (25 mm) were first created and then transported over a 25 day period and a

regenerate bone was formed using bifocal and trifocal bone transport. In 1995, Constantino and coworkers, successfully applied transport distraction to restore the continuity of a mandibular defect formed as a result of cancer resection following radiation therapy in a patient. <sup>(31)</sup> Block in 1996 presented the results of four cases with bone transport using a Synthes lengthening device. <sup>(32)</sup> Since then, bone transport has been sporadically us ed to treat bone defects caused by trauma or bone resection. Distraction of bone segments in these cases allows mandibular reconstruction without bone graffing. Most importantly, mandibular distraction recreates the alveolar ridge with its attached mucosa.

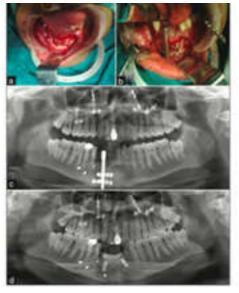

Figure 5. (a,b) Intra opera five image with distractor, (c) Panaromic radiograph showing distractor. (d) panaromic radiograph radiograph showing implants in place (pltient 5)

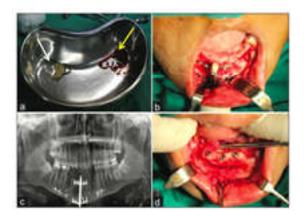

Figure 6. (a) Platel et-rich firbrin (white arrow) enriched with bone marrow as pirate (vellow arrow). (b.c) patient 6 with intra oral alveolar distractor in place D. Post implant placement

Alveolar ridge distraction: An intriguing application of the bone transport technique is the augmentation of the maxillary and mandibular alveolar ridges. These deformities were managed by a variety of surgical techniques, such as autogenous onlay bone graffing, alloplastic augmentation, connective tissue graffing or guided tissue regeneration. Each of these modalities, however, had their limitations. <sup>(33),(34)</sup> Alternatively, osteodistraction of the alveolar process provides superior reconstruction of these types of defects. Block and co-workers established the validity of distraction osteogenesis for alveolar ridge augmentation in canine mandible. <sup>(35)</sup> In 1996, Chin and Toth reported the first clinical application of vertical

mandibular alveolar distraction osteogenesis. (26) Following the clinical introduction of alveolar ridge distraction by Chin, the use of the technique, as well as the number of available devices, has increased tremendously. Similar to the intraoral device classification system, the alveolar ridge devices can be classified as (Figure 2) tooth-borne, bone-borne, and hybrid based on their fixation points. The bone-borne alveolar distraction devices, in turn, can be further classified based on their relationship to the bone, as either extra osseous or endosseous. Extraosseous alveolar distractors are placed on the lateral side of the alveolar bone and attached to the transport and host bone segments. Although extraosseous distractors can be applied for correction of local vertical defects and ankylosed teeth, soft tissue dehiscence or infection may arise due to stretching of the mucoperiosteal flap that covers the distractor. An example of this type of distractor is the TRACK vertical distractor for alveolar ridge augmentation developed by Hidding, Lazar, and Zoller from Germany. (36) For the endosseous devices, the distraction rod is inserted into the transport and host bone segments. Some, such as the LEAD System, are removed and placed by a dentoalveolar implant whereas others such as the DIS-SIS distraction implant are left place and used as the actual implant itself in

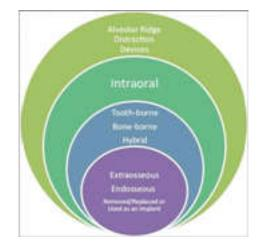

Figure 2. Classification of Alveolar distraction devices

**Periodontal ligament Distraction:** Another interesting modification of the bone transport technique has been experimentally and clinically applied by Liou and Huang. <sup>(37)</sup> This method is based on distraction of the periodontal ligament and is referred to as rapid canine retraction. Briefly, the technique involves premolar extraction followed by undermining of the interseptal bone distal to the canine to reduce bony resistance on the compression side. Next, the periodontal ligament is gradually stretched via distraction of the tooth-bearing segment and new bone is created mesial to the distally moving tooth. Importantly this is distinctly different from tooth movement into regenerate bone. The former involves movement of both a tooth and bone as new bone is generated, whereas the latter involves remodelling of bone as a tooth is moved into new bone.

**Cranial Distraction:** Distraction osteogenesis is a powerful tool for surgical reconstruction of complex deformities. Closure of posttraumatic and postoperative skull defects is an important subject of debate. Primary cranioplasty of skull defects minimizes the development of brain scars at the site of injury and quickly restores brain function, thereby preventing complications of post-trephination and epilepsy.

Also the layered closure of posttraumatic skull defects leads to a more physiologic activity of the brain. Earlier considering the low capability of regeneration of the cranial bone different plastic materials and bone substitutes were developed for closure of skull defects. However, artificial materials used currently for cranioplasty, can cause immune reaction in pediatric cases. Thus, cranial distraction osteogenesis can be a more valuable alternative. The first experimental investigation on cranial osteodistraction was performed in 1957 by Polezhaev and colleagues. <sup>(38),(9)</sup> They demonstrated that a critical-size skull defect could be filled with regenerate bone by transporting an osteotomized bone segment across the defect. In multiple experimental studies, Ilizarov and colleagues and later several other authors, demonstrated that cranial bones respond to gradual stretching similar to the long bones and are characterized by formation of a typical distraction regenerate. A study was carried out on canines in which three cranial bon e transport techniques were introduced along with detailed description of the different stages of cranial regenerate bone formation. Thus these experimental studies revealed that cranial bones respond to tensional stresses in a manner similar to long bones and are characterized by the formation of a typical distraction regenerate. Several distraction osteogenesis techniques have now been applied clinically for reconstruction of cranial deformities and cranial vault defects. Various external and internal devices have been designed for use in cranial distraction in which cranial and midface distraction has been successfully conducted for correcting cranio facial deformities of various degrees like Crouzon's syndrome, Apert's syndrome, Pfeiffer's syndrome and midface abnormalities secondary to craniofacial anomalies. Simultaneous midface and forehead distraction using internal devices after Le Fort IV osteotomy has also been reported. <sup>(1)</sup> An external distraction device (Penning Dynamic Wrist fixator, Orthofix, Inc, Richardson, TX) was used following the conventional Le Fort III osteotomy. Using multiple internal devices, the midface and forehead can be distracted in different directions simultaneously.

Use of Indigenous appliances: In a developing and economically restrained country like ours, the choices of treatment are restricted. An expensive proprietary distractor is beyond the reach of the common man. Indigenously designed unidirectional stainless steel distraction appliances for horizontal mandibular lengthening, vertical ramus lengthening, maxillary and midface advancement, bone transport and alveolar ridge augmentation were used in our cases. An effort has been made to incorporate necessary features of the western distractors at an affordable price. All the distractors are made up of 316L stainless steel of density 4.2. Some are custom made to suit individual anatomic situations. Right and left maxillary and mandibular distractors are separately available. They are light, non-bulky and miniaturized with intraoral distraction ports. They are also easy to handle and fixation is done with monocortical screws. A maximum of 25 mm distraction is possible. They are available in 4 sizes, 10 mm, 15 mm, 20 mm and 25 mm. The indigenous transport devices used by us are of two types: bifocal and trifo cal. In bi focal bone transport, one transport disc is created and moved from the residual host bone segment through the defect towards the residual target bone segment (docking site). In trifocal transport distraction, 2 transport discs are created from both residual bone segments and simultaneously moved centripetally towards each other so that they meet in the centre of the defect (docking site).

The application of distraction osteogenesis offers novel solutions for surgical -orthodontic management of developmental anomalies and defects of the craniofacial skeleton. Osteodistraction provides a means whereby bone may be modeled into different shapes to more adequately address the nature of skeletal deformities and asymmetries. Similar to distraction osteogenesis in the long bones, cranio facial osteodistraction evolved from skeletal traction, osteotomy techniques and external fixation methods. As demonstrated by the experimental studies, the underlying biologic mechanisms of craniofacial distraction are also comparable to that of long bones. As clinicians begin applying this new technique, they will quickly realize that there is a learning curve associated with distraction osteogenesis. Although the technique has a great potential, it is not without inherent complications, most of which have already been encountered during the long history of limb lengthening and two decades of cranio facial osteodistraction. By learning from the orthopedic and initial cranio facial distraction experience, clinicians using osteodistraction to treat deformities of the head and neck can minimize the potential complications associated with distraction osteogenesis. This learning process has prompted us to modify various distraction devices for better results with fewer complications. This has led to an evolution of various distraction devices from bulky extraoral to miniaturized submerged intraoral devices. The costly imported distractors have also compelled us to explore the possibility of designing, manufacturing and then applying them clinically in various cases.

The concept of bone transport and its further applications like alveolar ridge augmentation, periodontal ligament distraction and cranial distraction are still redefining themselves in helping to navigate to future advances in our field of Oral and Maxillofacial Surgery. As we become more comfortable with mere application of exciting techniques, we will most certainly begin to find more novel uses for it, as well as different iterations of previous uses. The future development of craniofacial osteodistraction will almost certainly establish a more complete understanding of the biology of new bone formation under the influence of gradual distraction.

### Major trends will include

- A more detailed description of the effect of gradual bony distraction on the surrounding soft tissues,
- Refinement of distraction protocols,
- Modification of distraction techniques,
- Further development of distraction devices, enhancement of regenerate maturation with pharmacologic agents, such as growth factors and cytokines, and
- Development of new techniques to monitor distraction regenerate formation and remodelling.

## REFERENCES

- Hegab AF, Shuman MA. Distraction Osteogenesis of the Maxillofacial Skeleton: Biomechanics and Clinical Implications. Open Access Scientific Reports. 2012; 1(11):509.
- Codivilla A. On the means of lengthening, in the lower limbs, the muscles and tissues which are shortened through deformity. Am J Orthop Surg. 1905; (2):353-357.

- 3. Ilizarov GA. The principles of the Ilizarov method. Bull Hosp Joint Dis Orthop Inst. 1988; 48(1):1-11.
- 4. Ilizarov GA. The tension-stress effect on the genesis and growth of tissues: Part II. The influence of the rate and frequency of distraction. Clin Orthop Relat Res. 1989; (239):263-285.
- 5. Ilizarov GA. The tension-stress effect on the genesis and growth of tissues. Part I. The influence of stability of fixation and soft-tissue preservation. Clin Orthop Relat Res. 1989; (238):249-281.
- Snyder CC, Levine GA, Swanson HM, and Browne EZ, Jr. Mandibular lengthening by gradual distraction. Preliminary report. Plast Reconstr Surg. 1973; 51(5):506-508.
- McCarthy JG, Schreiber J, Karp N, Thorne CH, and Grayson BH. Lengthening the human mandible by gradual distraction. Plast Reconstr Surg. 1992; 89(1):1-8; discussion 9-10.
- Chin M, Toth BA. Distraction Osteogenesis inmaxillofacial surgery using internal devices: review offive cases. J Oral Maxillofac Surg. 1996; 54: 45-53.
- 9. Chin M. Distraction Osteogenesis for dental implants. Atlas Oral Maxillofac Surg Clin North Am. 1999; 7:41-63.
- Molina F, Ortiz Monasterio F. Mandibular elongation andremodeling by distraction: a farewell to majorosteotomies. Plast Reconstr Surg 1995; 96:825-840.
- 11. Bouletreau PJ, Warren SM, and Longaker MT. The molecular biology of distraction osteogenesis. JCraniomaxillofac Surg. 2002; 30(1):1-11.
- 12. Al-Aql ZS, Alagl AS, Graves DT, Gerstenfeld LC, andEinhorn TA. Molecular Mechanisms Controlling Bone Formation during Fracture Healing and Distraction Osteogenesis. J Dent Res. 2008; 87(2):107-118.
- Meyer U, Kruse-Losler B, and Wiesmann HP. Principles of bone formation driven by biophysical forces in cranio facial surgery. Br J Oral Maxillofac Surg. 2005; 44(4):289-295.
- 14. Andrade N, Gandhewar T, and Kalra R. Development and evolution of distraction devices: Use of indigenous appliances for Distraction Osteogenesis-An overview. Ann Maxillofac Surg. 2011 1(1):58-65.
- Hayter JP, Cawood JI. Oral rehabilitation with endosteal implants and free flaps. Int J Oral Maxillofac Surg. 1996; 25:3-12
- 16. Chang YM, Santamaria E, Wei FC, Chen HC, Chan CP, Shen YE, Hou SP. Primary insertion of osseointegrated dental implants into fibula osteoseptocutaneous free flap for mandible reconstruction. Plast Reconstr Surg. 1998; 102:680-688
- 17. McCarthy JG: Distraction of the Cranio facial Skeleton. New York, Springer-Verlag, 1999.
- 18. Nocini PF, Wangerin K, Albanese M, Kretschmer W, Cortelazzi R. Vertical distraction of a free vascularized fibula flap in a reconstructed hemimandible: case report. J Craniomaxillofac Surg. 2000; 28:20-24
- Smolka K, Meyer U, Joos U, Kleinheinz J. Mandibular distraction osteogenesis: Strain-related bone remodeling for complex anomalies in orthognathic surgery. In: Diner PA, Vasquez MP (Eds.), International Congress on
- 20. Nocini FP, Albanese M, Prato EB, D'Agostino A. Vertical distraction Osteogenesis of the mandible applied to an iliac crest graft: report of a case. Clin Oral Impl Res. 2004; 15:366-370.
- 21. Kürkcü M, Benlidayi ME, Kurtoğlu C, Kesiktaş E. Placement of implants in the mandible reconstructed with free vascularized fibula flap: comparison of 2 cases.

Oral Surg Oral Med Oral Pathol Oral Radiol Endod. 2008; 105:e36-e40

- 22. Wu YQ, Huang W, Zhang ZY, Zhang ZY, Zhang CP, Sun J. Clinical outcome of dental implants placed in fibula-free flaps for or facial reconstruction. Chin Med J. 2008; 121:1861-1865.
- 23. Natu SS, Ali I, Alam S, Giri KY, Agarwal A, Kulkami VA. The biology of distraction Osteogenesis for correction of mandibular and craniomaxillofacial defects: A review. Dent Res J (Isfahan). 2014 11(1):16-26.
- 24. Brown JS, Barry C, Ho M, Shaw R. A new classification for mandibular defects after oncological resection. Lancet Oncol. 2016; 17:e23-e30
- 25. Balaji SM. Total reconstruction of mandible by transport distraction after complete resection for benign and malignant tumors. Indian J Dent Res. 2016; 27:205-12.
- 26. Baskaran M, Arularasan SG, Divakar TK, Thirunavukkarasu R. Treatment of Micrognathia by Intraoral Distraction Osteogenesis: A Prospective Study. Ann Maxillofac Surg. 2017; 7(1):37-44.
- 27. Mehrotra D, Howladar D, Bhutia DP. Simultaneous maxillomandibular distraction Osteogenesis in hemifacial microsomia: Report of 7 cases. J Oral Biol Cranio fac Res. 2017; 7(2):147-152.
- 28. Saito N, Funayama A, Arai Y, Suda D, Takata Y et al. Vertical distraction Osteogenesis of a reconstructed mandible with a free vascularized fibula flap: a report of two cases. Maxillofacial Plastic and Reconstructive Surgery. 2018; 40:32.

\*\*\*\*\*\*